

# Tube Digestif: Estomac Fundus

En diaporama Cliquez sur les cadres pour agrandir, et sur les mignonnettes pour le retour  
Lien pour observer toutes les images, dans la dernière diapo

# Digestive Tract: Stomach Corpus

In Slide Show mode Click on the frames to enlarge, and on the reduced images to go back  
Link to view all the pics in the last slide

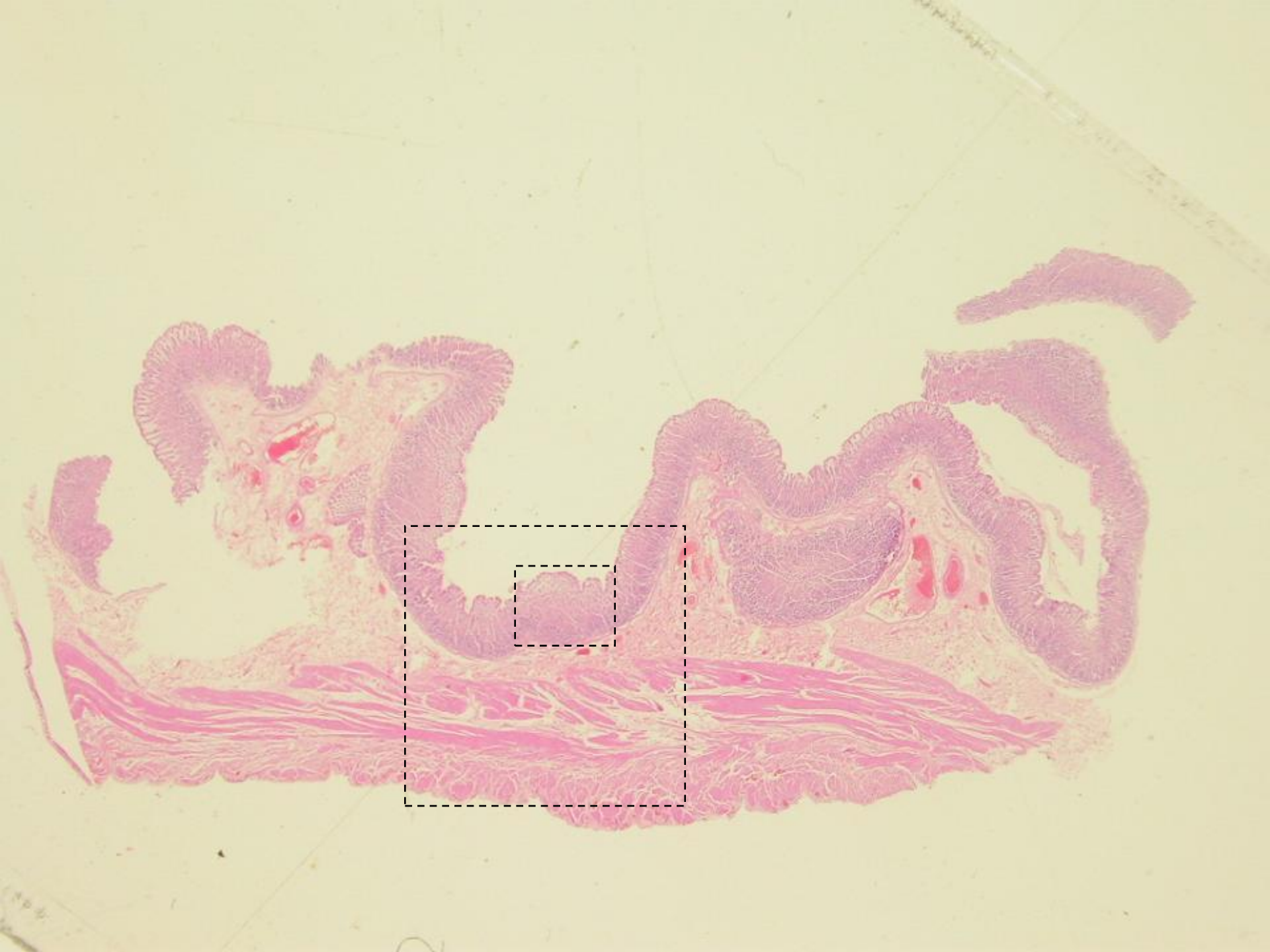

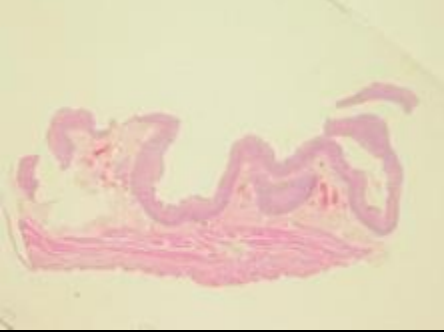

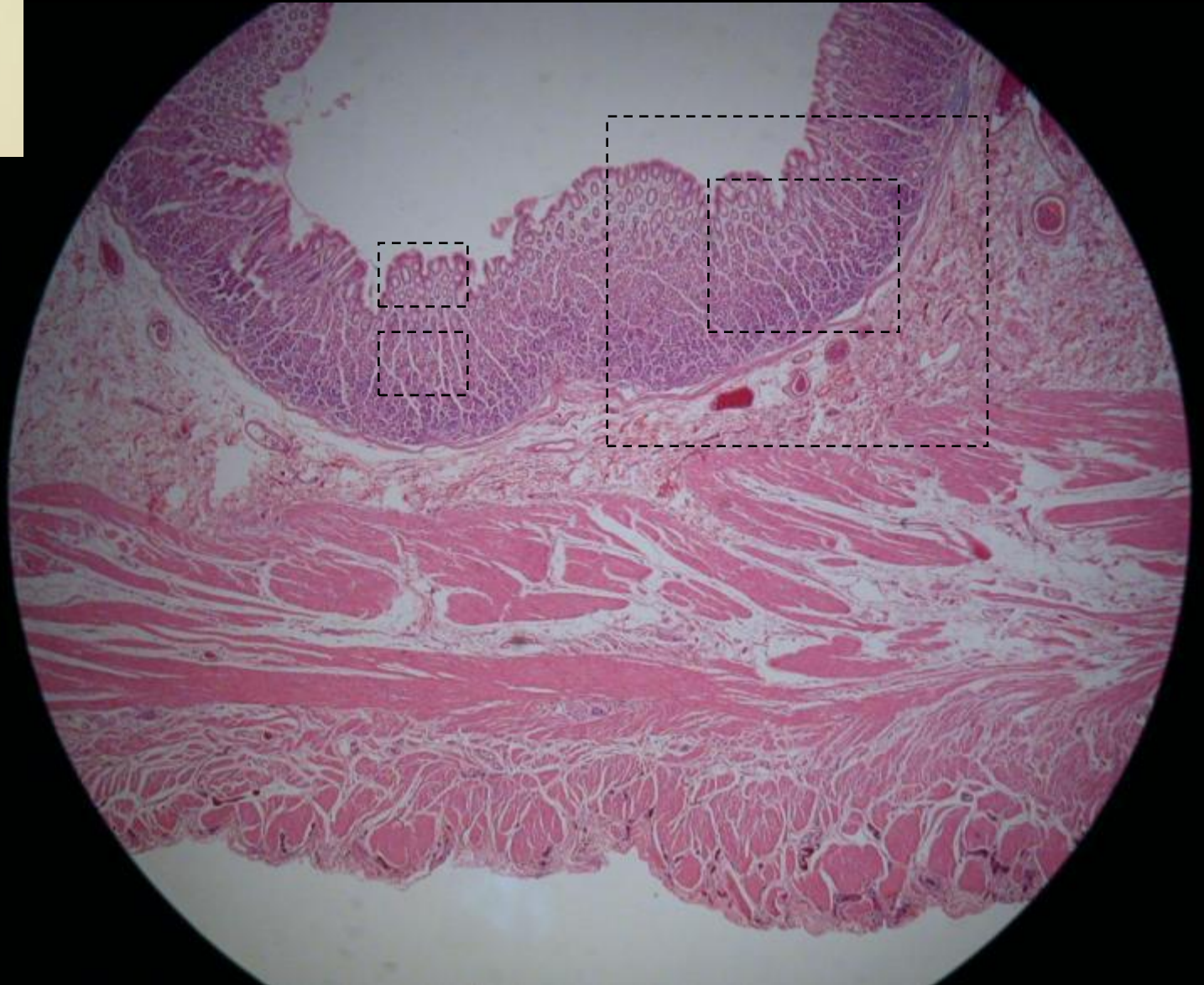

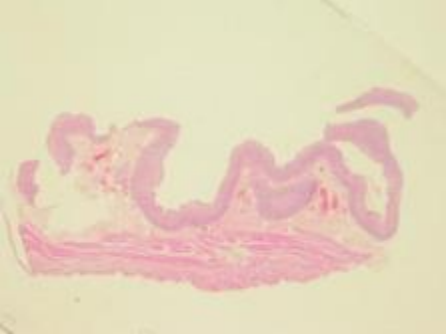

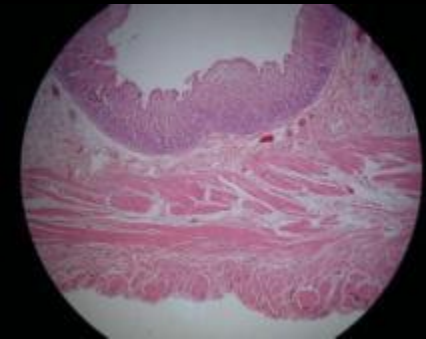

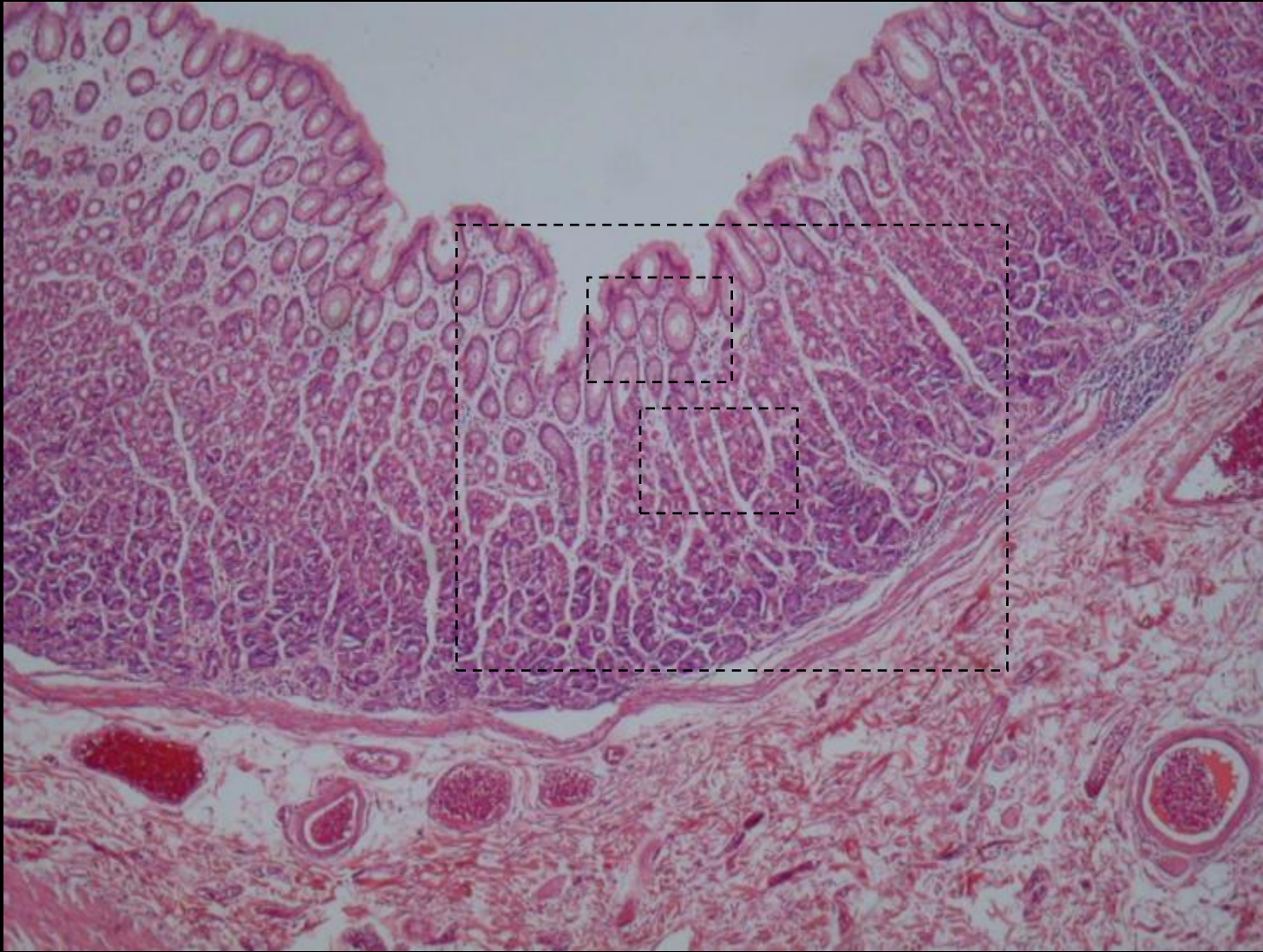

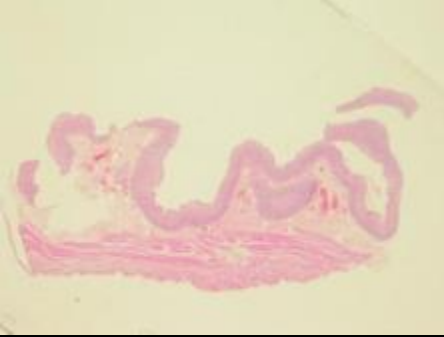

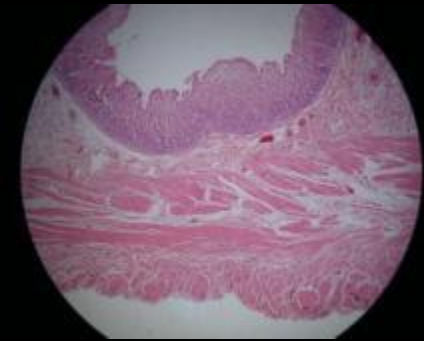

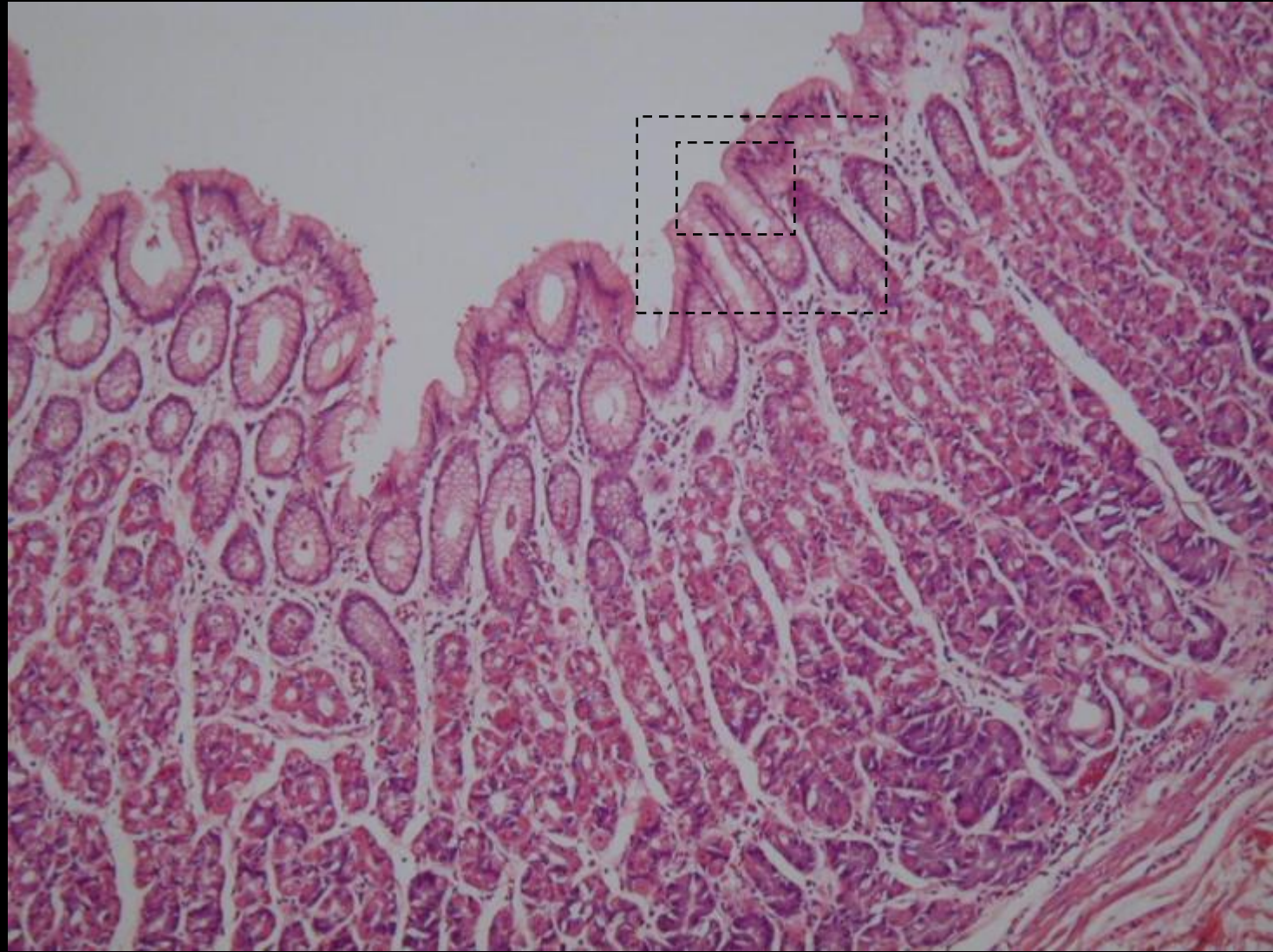

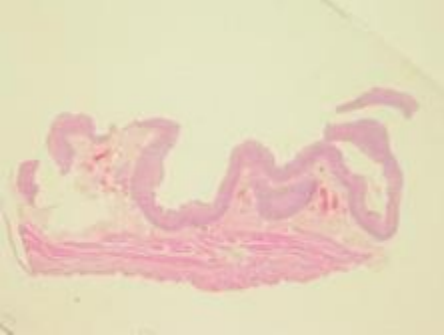

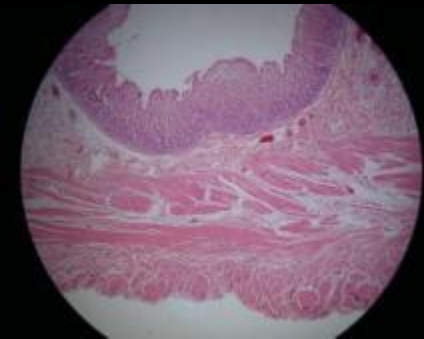

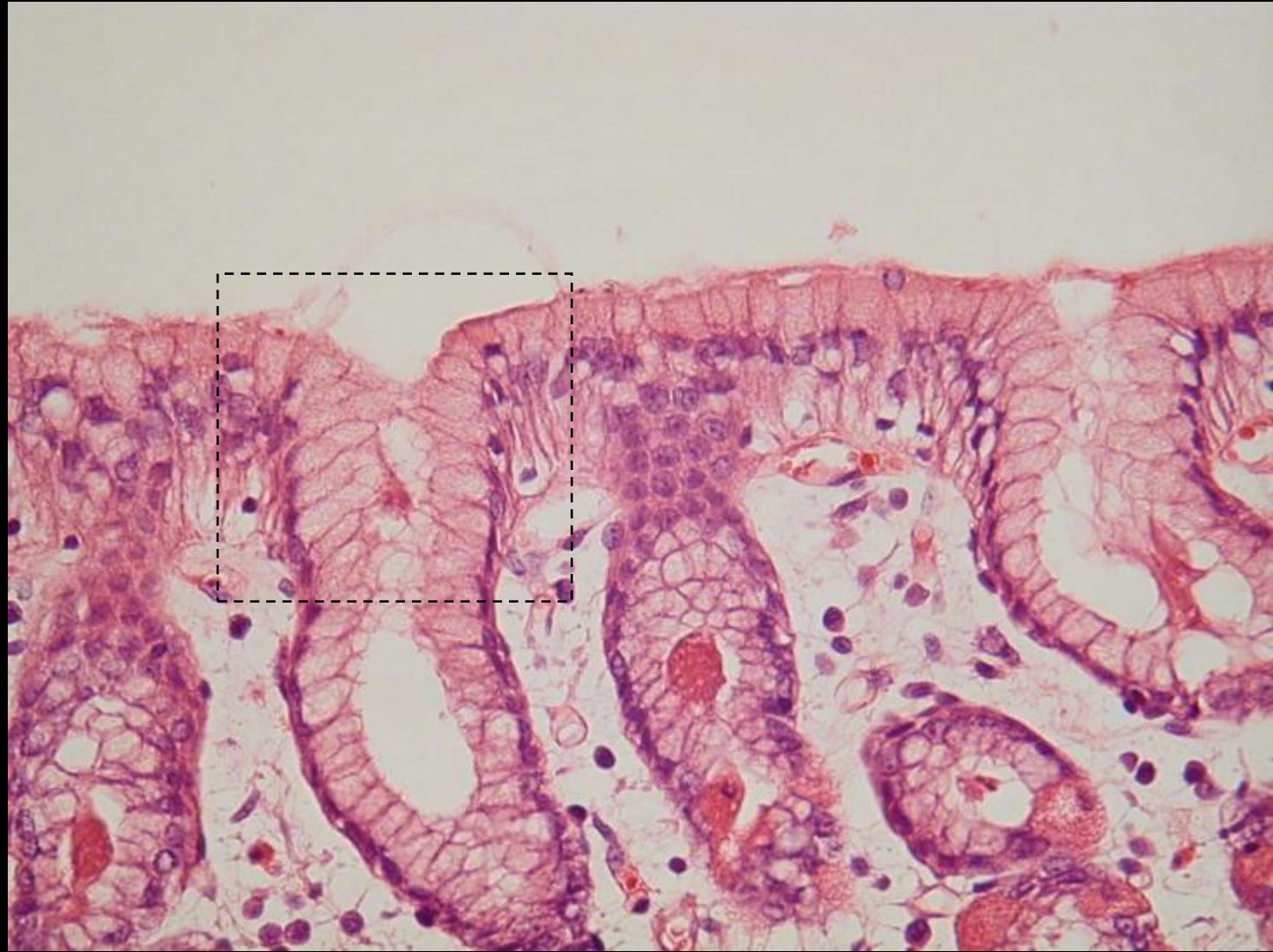

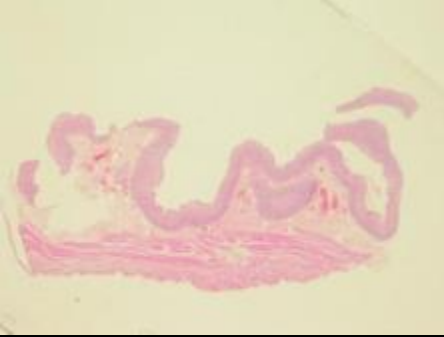

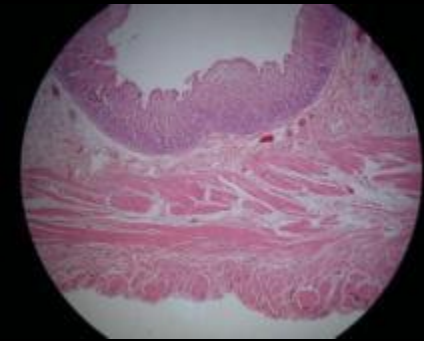

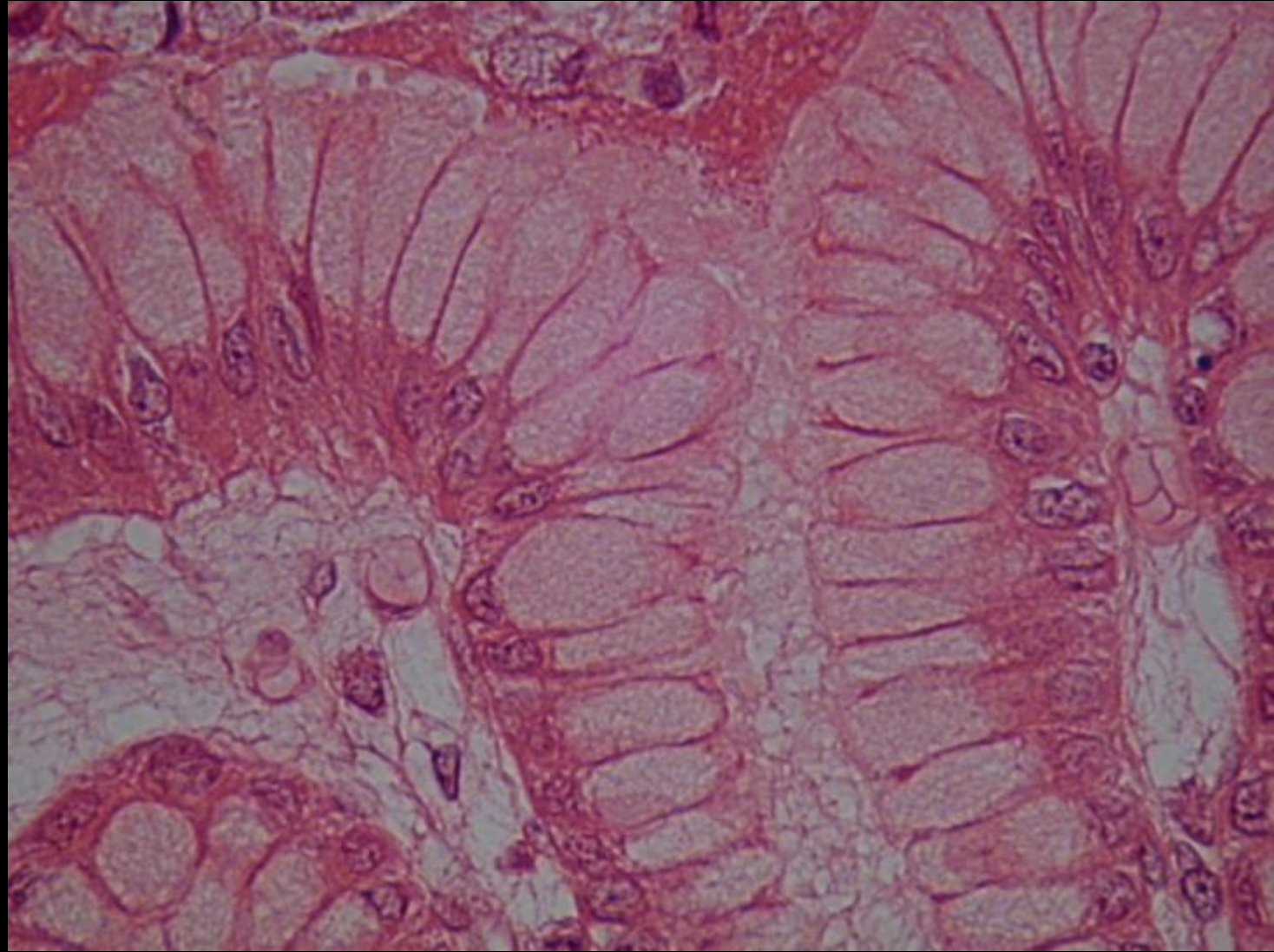



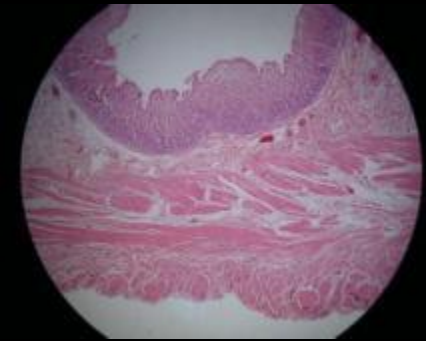

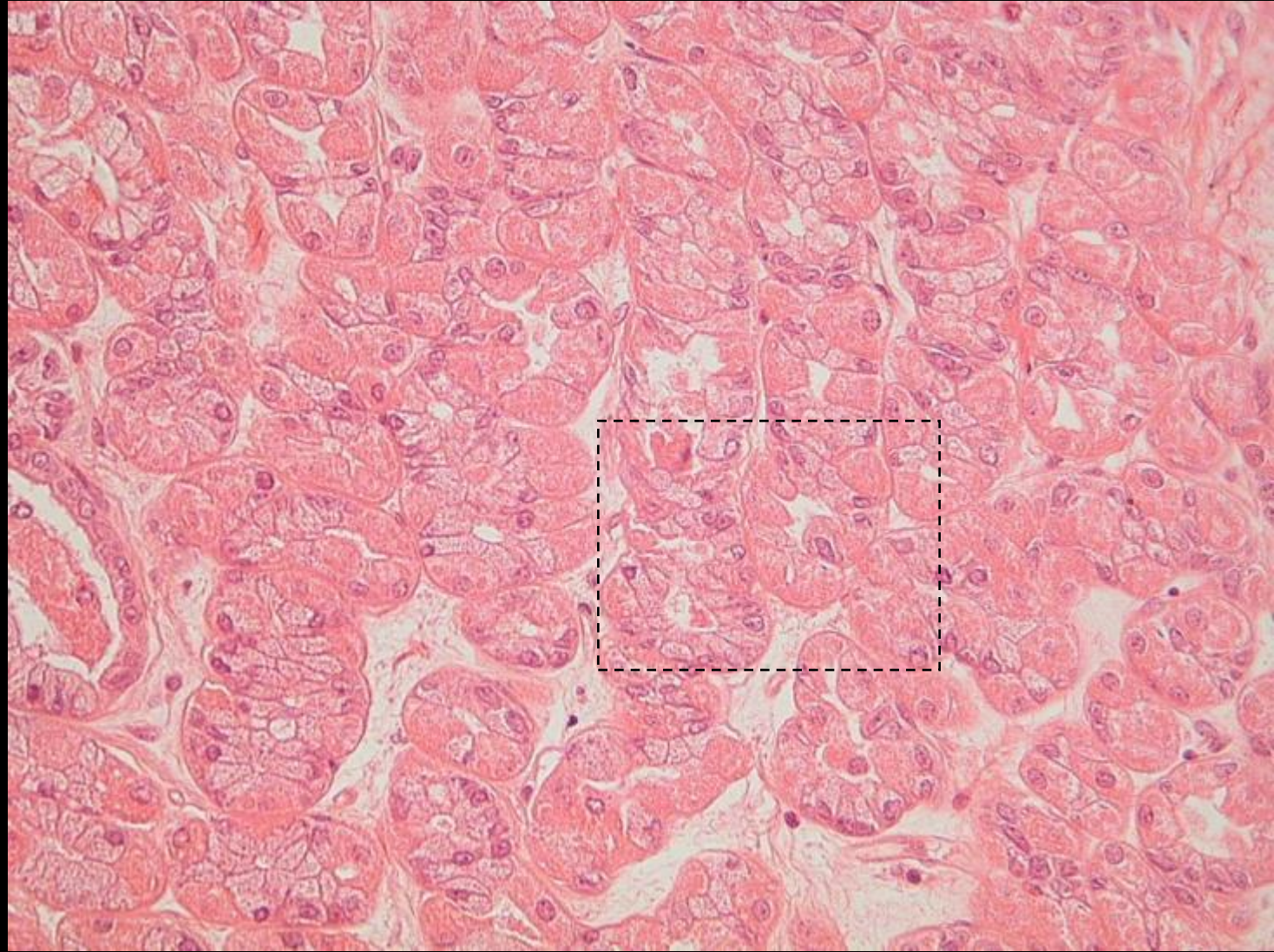





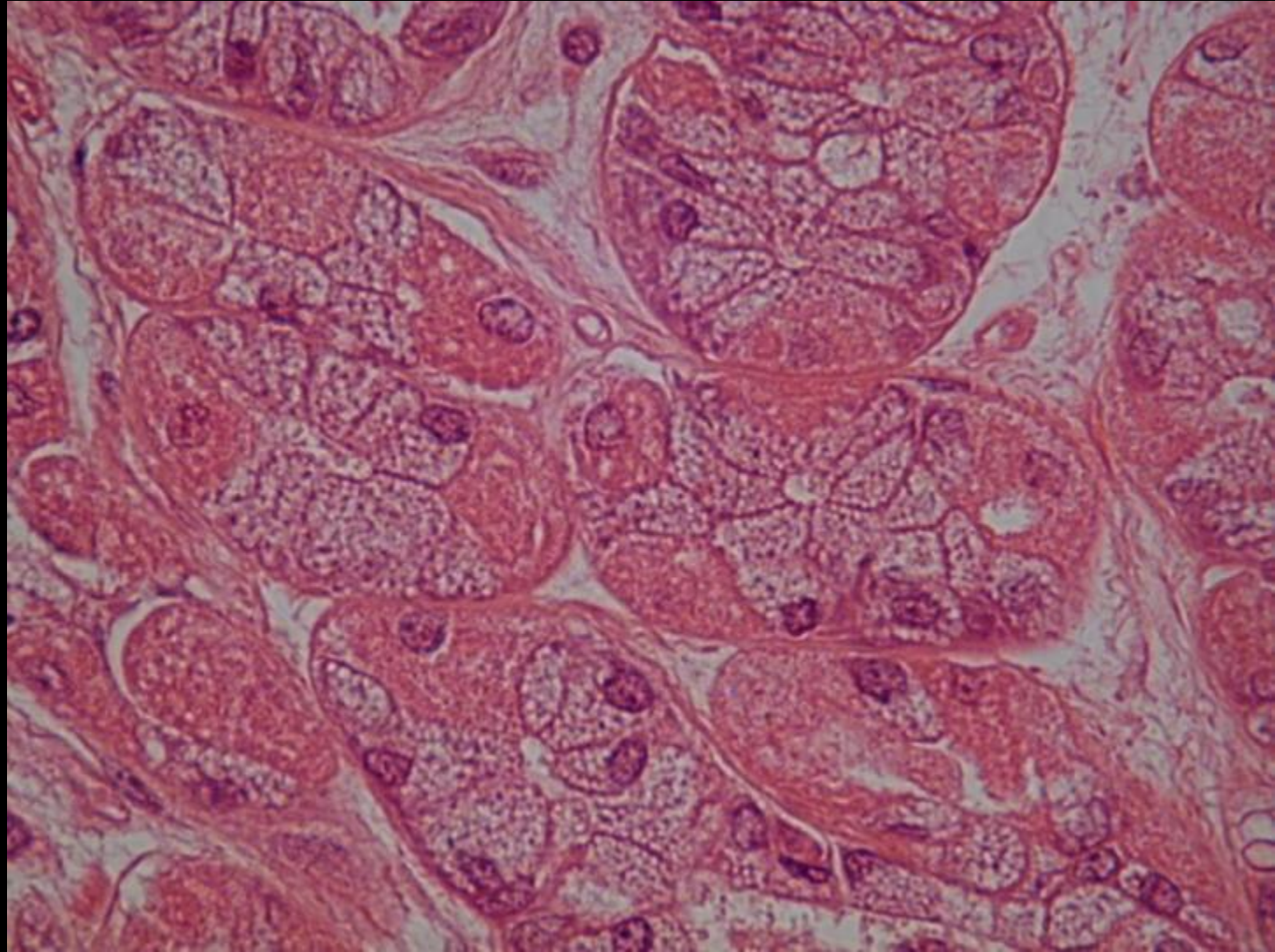

[Click here](#)  
[Images](#)